Costenbader Lecture

Glaucoma in Children: Are We Making Progress?

<u>Albert W. Biglan, MD</u>

Background: Glaucoma in children presents difficult clinical challenges. Even when appropriately treated, blindness can occur. Design: Retrospective interventional case series and literature review. Methods: All clinical records of children seen by the author with a diagnosis of glaucoma established before 16 years of age were reviewed from 1977 to 2003. Glaucoma was classified as primary infantile, aphakic, syndrome-related, and secondary. The best-corrected visual acuity, refractive error, configuration of the optic nerve cup, and perimetry were recorded. The intraocular pressure (IOP) for each visit was recorded. IOP measurements of 19 mm Hg or less were considered "good." The percentage of "good" readings was calculated for each eye. Representative visual acuities, refractive errors, IOP, disk configuration, and perimetry were recorded at 6, 12, 18, and 24 years of age for each patient. The admitting ophthalmologic diagnosis for each child at the Western Pennsylvania School for Blind Children was recorded from 1887 to 2003. **Results:** One hundred twenty-six children (204 eyes) were studied: infantile glaucoma, 52 eyes; aphakic glaucoma, 40 eyes; syndrome associated, 69 eyes; and secondary glaucoma, 43 eyes. The mean follow-up was 11.6 years (1 to 30 years). Overall, 60 (29.4%) of 204 eyes had a 6/12 (20/40) or better corrected visual acuity at the most recent visit. The percentage with this acuity remained stable throughout the follow-up period. Eyes with infantile glaucoma had the best acuity, and 40% had 6/12 (20/40) or better. Amblyopia was common and responded to treatment. Eyes with aphakic glaucoma had the worst acuity with only 10% achieving 6/12 or better. These eyes had a bimodal onset of glaucoma; eyes with an early onset had an angle closure configuration and eyes with a delayed onset had an open angle. Early cataract removal and microcornea were risk factors for glaucoma. If the IOP was maintained at 19 mm Hg or less (good) on 80% of the determinations over time, the optic nerve cup compared with the diameter of the optic nerve (C/D ratios) were stable. Eight patients had multiple, good quality, visual fields performed over 3 to 15 years. If the patients had "good" IOP on 70% of the measurements, the visual fields remained stable. A historical perspective of glaucoma control was gained by looking at the admitting diagnosis at the Western Pennsylvania School for Blind Children. From 1910 to 1970, an average of 9.2 children blind due to glaucoma were admitted each decade. From 1971 to 2003, there were only three children with glaucoma admitted over 30 years. Conclusion: Removal of congenital cataracts should be delayed until 3 to 4 weeks of age. Consideration should be given for using 19 mm Hg or less to measure the success of glaucoma treatment in children. Treatment of amblyopia is as important as IOP control in children. Imaging technology such as optical coherence tomography and measurement of central corneal thickness may play an important future role in the assessment of children with suspected or known glaucoma. (J AAPOS 2006;10:7-21)

RECOGNITION OF FRANK D. COSTENBADER, MD

F rank D. Costenbader, MD, was the first ophthalmologist who had the courage and foresight to limit his practice to treating children and eye problems related to children. What seems to be a logical extension of ophthalmology for those of us today must have been a courageous, thinking "out-of-the-box" step for Dr. Costenbader.^{1,2}

In the 1930s and early 1940s pediatric ophthalmology did not exist. Dr. Costenbader, after 10 years of practice, made the decision to devote his career solely to the care of infants and children, a decision that members of AAPOS have also made.

Dr. Costenbader was a true advocate for children, an educator, and a man with vision. At the start of his practice, fellowships, as we know them, did not exist. Preceptorships were the way of educating ophthalmologists who would care for children. Marshall M. Parks, MD, was selected as Dr. Costenbader's first preceptee. This mentoring process was strengthened by establishing the Department of Ophthalmology at Children's Hospital in Washington, DC. In 1963, a formal training program in

From the University of Pittsburgh School of Medicine, Department of Ophthalmology, Cranberry Township, PA, USA

The author has no financial interest in the contents of this article

Submitted March 15, 2005.

Revision accepted October 3, 2005.

Reprint requests: Albert W. Biglan, MD, Pediatric Ophthalmology and Strahismus, Inc., Two Landmark North Suite 300, 20397 Rte. 19 North, Cranberry Township, PA 16066 (e-mail: abiglan@bellatlantic.net)

Copyright O 2006 by the American Association for Pediatric Ophthalmology and Strahismus.

^{1091-8531/2006/\$35.00 + 0} doi:10.1016/j.jaapos.2005.10.001

pediatric ophthalmology was established at the Children's Hospital Medical Center. Many of our membership are graduates of this program.²

In honor of Dr. Costenbader's efforts, the Costenbader Alumni Society was established and it continues to advance education, foster scholarship, and provide advocacy for children and their related eye conditions.

Unfortunately, I have never had the honor of meeting Dr. Costenbader. However, I feel as if I have known him through his publications and the informal recounting of Drs. Parks and O'Neill, and many others.

INTRODUCTION

All of us have been exposed to children with visionthreatening problems and glaucoma may be one of the most vexing of these. Over the 28 years that I have been in practice, we have witnessed some major advances in the diagnosis and treatment of childhood glaucoma. For example, we now have automated perimetry, ophthalmic imaging, optical coherent tomography (OCT), (Carl Zeiss Meditec, Inc. Dublin, CA.) corneal pachymetry, and the Tono PenTM (Mentor, Norwell, MA) to improve our diagnostic capabilities.

We have seen the replacement of miotics and epinephrine derivatives with more effective beta-blockers and selective alpha-agonists. Prostaglandin analogs and topical carbonic anhydrase inhibitors are now available for expanded medical treatment options.

Surgical treatment has been enhanced by better understanding of the anatomy of the filtration angle in primary infantile glaucoma, refinement of guarded filtration procedures, supplementation of filtration with 5-fluorouracil and mitomycin-C, the addition of silastic tube to plateshunts, with and without pressure regulating valves, and improvement in cyclodestructive procedures using the Nd: YAG laser, the diode laser, or endocyclophotocoagulation (ECP).

The recent prospective studies of glaucoma in adults, Ocular Hypertensive Treatment Study (OHTS), The Early Manifest Glaucoma Trial (EMGS), Collaborative Normal Tension Glaucoma Study (CIGTS), and the Advanced Glaucoma Intervention Study (AGIS), have provided us with information on the course of glaucoma in adults.³⁻¹² From these studies, and others,¹³⁻¹⁵ we have learned that, in adult's eyes that have ocular hypertension, the risk for progression to unilateral blindness over 15 years in untreated patients was 1.5 to 10.5% and in treated patients it was only 0.3 to 2.4%.⁶ There is a high correlation between the level of intraocular pressure (IOP) and loss of visual field.^{4,14} We have also learned that the worse the initial condition of the eye is with respect to glaucoma damage, the lower the IOP needs to be to prevent further blindness.¹⁵ Lower IOP is associated with reduced progression of visual field deterioration.⁴ In adults treated with anti-metabolite-assisted filtration, a reduction of the mean preoperative IOP from 26 mm Hg to a mean of 11

mm Hg resulted in stable visual fields for 5 years in 95% of treated patients.¹² Over 6 years, patients in the EMGT study showed that each higher or lower millimeter of mercury of IOP on follow-up was associated with an approximate 10% increase or decrease in progression as measured by perimetry and photographic disk criteria.⁵ Treatment for open-angle glaucoma in adults is effective. It results in lower rates of progression than control groups, but treatment does not necessarily guarantee a lack of progression of glaucoma related damage.⁵ The prospective studies in adults have shown that the central corneal thickness should be considered when assessing the IOP.7 Patients with thin corneas have a greater risk for developing glaucoma damage.⁷ We have also learned that glaucoma is an intraocular pressure-sensitive optic neuropathy and that, over relatively short periods, 4 to 8.5 years, even small differences in the IOP at the low end of the treated IOP range may be critical.⁹

Similar prospective collaborative studies do not exist for children. Glaucoma is relatively uncommon, and it is unlikely that similar studies will be initiated for children. We must therefore use data obtained from studies of adults to guide us in the treatment of children. The anticipated longer life expectancy, the uncommon occurrence, the difficulty in examination, and the challenge of measuring treatment effect early in life conspires to make management of glaucoma in children difficult.

The hypothesis for this presentation is that advances in diagnosis and treatment have improved the outcome in children with glaucoma over the past three decades. I would like to test the hypothesis by examining changes in the population at the Western Pennsylvania School for Blind Children and also share with you the experience that I have gained over the years. More than this, I wish to challenge our young ophthalmologists to become interested in this topic and to stimulate them to seek new and more effective treatments for children with glaucoma.

Glaucoma in children is a large topic to cover. I will focus on the classification of glaucoma, evaluation techniques, and new treatment modalities. I will present data from a longitudinal study of a cohort of our patients with primary infantile, secondary, syndrome-related, and aphakic glaucoma and give some recommendations for target pressures to seek in this population. Finally, I will close with results of our effort to control childhood glaucoma in our region.

PATIENTS AND METHODS

In preparation for this presentation, I have reviewed my reprint files on glaucoma. After submitting the protocol for this retrospective study to the University of Pittsburgh Institutional Review Board and receiving approval for this study, I reviewed the clinical records of examinations of 126 patients (204 eyes) with childhood glaucoma. A diagnosis of glaucoma was established by at least two of the following criteria: (1) repeated IOP measurements over 22 mm Hg; (2) cupping of the optic nerve consistent with glaucoma; and (3) visual field loss consistent with glaucoma. Clinical records were eliminated if glaucoma was diagnosed after age 16, if the glaucoma occurred as a result of trauma, if there were insufficient data such as fewer than three visits, or if a patient was evaluated for a second opinion or in consultation. Fifty-two eyes had primary infantile glaucoma, 40 had aphakic glaucoma, 69 eyes had syndrome-associated glaucoma, and 43 had secondary glaucoma. These children have been followed for an average of 11.6 years (range 1 to 30).

A review of the admitting ophthalmologic diagnosis of all children admitted to the Western Pennsylvania School for Blind Children from 1887 to 2003 was conducted. The five most common diagnoses were tabulated in 10-year intervals over 116 years.

Definition and Classification

What is glaucoma? Current thinking holds that glaucoma is a pressure-sensitive, neurodegenerative disease of the optic nerve, associated with retinal ganglion cell death and subsequent axonal loss and nerve damage as reflected by cupping of the optic nerve, loss of visual field, and, in its later stages, blindness.^{6,9} In children, the causes for glaucoma are multiple; the onset is variable, and the treatments and outcomes are different. Glaucoma may be associated with conditions that are life-limiting. Studies reported often leave us with incomplete information: they use inconsistent terminology, different age and diagnostic criteria, and they often study a mixture of conditions that cause glaucoma and select variable levels of intraocular pressure for diagnosis and measuring treatment effect. Some studies report acuity results for eyes, and others report the acuity in the best eye for a patient.^{16,17} To learn more about this condition, we must develop uniform agreement on the nomenclature, classification, and reporting standards so we can better study and compare conditions that cause glaucoma in children. John Flynn, MD, and others made a great contribution to the study of retinopathy of prematurity by developing the International Classification of retinopathy of prematurity (ROP). We must develop a classification system that is universally accepted and clinically meaningful and at the same time recognizes the different etiology and mechanisms that cause glaucoma in children. There are many classifications offered that fulfill this need: Schaffer-Weiss; Hoskins, deLuise, and Anderson; Allen Beck; Pickering, Wong, Dickens, and Hoskins; Papadopoulos and Khaw; and Freedman and Walton have all offered classifications of glaucoma that are useful to the clinician.¹⁸⁻²⁶ Table 1 represents a synthesis of these classifications. This categorization is clinically useful in counseling parents, planning procedures, and comparing results. For example, treatment results achieved for primary infantile glaucoma will differ depending on the age at onset. It was Dr. Costenbader who was one of the first to recognize that treatment and results will be different de-

TABLE 1 Glaucoma classification for children*				
Primary glaucoma:				
1. Primary infantile glaucoma				
(i) Congenital: birth to 1 month				
(ii) Infantile: 1 month to 2 years				
(iii) Late onset after 2 years				
2. Autosomal dominant juvenile				
3. Primary angle closure				
Syndrome-related glaucoma⁺				
(i) Sturge Weber				
(ii) Aniridia				
(iii) Rubenstein–Taybi				
(iv) Lowe syndrome				
(v) Goniodysgenesis				
(a) Axenfeld syndrome				
(b) Rieger syndrome				
(c) Peter syndrome				
Secondary glaucoma:				
1. Traumatic glaucoma				
(i) Acute glaucoma				
(1) Hyphema				
(2) Ghost cell glaucoma				
(ii) Late onset				
(1) Angle recession				
(2) A V fistula				
2. Secondary to neoplasm				
3. Secondary to inflammation				
4. Steroid induced				
5. Lens-induced subluxation				
6. Aphakic				
(i) Angle closed, early onset				
(ii) Angle open, delayed onset				

*Modified from Beck.23

†Not inclusive of all syndromes with glaucoma as a component.

pending on the age at the time of onset of glaucoma.²⁷ Treatment results will also differ regarding the extent of progression at the time of diagnosis and the condition that causes glaucoma. Results will be very different when comparing to glaucoma in a child with Sturge Weber syndrome to one treated for primary infantile glaucoma.²⁸ Separation of aphakic glaucoma into early onset, frequently with an angle closure mechanism, and delayed onset, usually with an open-angle configuration, will influence the method of treatment and the results achieved. Glaucoma associated with syndromes has responses to treatment that vary with the syndrome. When confronted with a child with a recognized syndrome, the clinician is well advised to seek out current information that is specific for that particular condition.

For analysis and reporting purposes, I have divided our cohort of patients into four groups: primary infantile; aphakic glaucoma; syndrome-associated glaucoma; and secondary glaucoma. Children with traumatic glaucoma have been excluded.

Evaluation of Children

In addition to standard questions about light sensitivity, clouding of the cornea, enlargement of the eye, and pre-

Patient	Age at Measurement (years)	Phakic Eye	Aphakic Eye	Aphakic Eye
1	16	631	736*	
2	22		585*	585*
3	16	544	648*	
4	25		678*	660*
5	17		615*	684*
6	23	584	679*	
7	18	582	630*	
8	15	630	709*	
	Mean phakic	594	Mean aphakic	655

Table 2 Central corneal thickness in children with delayed onset aphakic glaucoma

*Glaucoma.

and perinatal events, we should include questions regarding exposure to topical steroids. Ohji, Kinoshita, Ohmi, et al have described pressure elevations as high as 30 mm Hg after only 2 weeks of topical 0.1% dexamethasone.²⁹

Over the past three decades, knowledge of the genetics and hereditary patterns has increased exponentially from prior understanding of the "multifactorial" inheritance patterns.^{30,31} Middle Eastern populations show an increased predilection for primary infantile glaucoma.²⁵ The mapping of chromosomes with study of the chromosome loci for individual conditions such as Axenfeld–Rieger syndromes and aniridia is now common.^{32,33} A comprehensive list of these discoveries is beyond the scope of this study, but undoubtedly, there will continue to be advances as these investigations progress. One must be constantly vigilant in reviewing descriptions of new entities that have an association with glaucoma.³⁴

Diagnostic Measures

In 1980, Parks made the observation that a myopic change in the refraction was helpful in following children with infantile glaucoma.³⁵ Egbert and Kushner and others have made a similar observation in children with aphakia.^{36,37} We have observed that the change in the fit of a previously well-fit rigid gas-permeable contact lens in aphakic eyes can also suggest a pressure elevation.

Optic nerve cupping that is asymmetric can suggest glaucoma.³⁸ Reversal of cupping in young children occurs with control of IOP.^{39,40} Quigley explained the cupping by damage and loss of nerve fibers, and the enlargement of the scleral canal with increases in the IOP, because relatively elastic connective tissue present in the optic nerve head in the first year of life.^{39,40} The scleral canal enlargement can in turn exaggerate the apparent size of the cup. Chaturvedi, Hedley-Whyte, and Dreyer demonstrated a reduction of the magnocellular cell density in the lateral geniculate body with cupping in adults. It is probable that reversal of the cupping in children is not associated with an increase in number or recovery of the damaged retinal ganglion cells.⁴¹

The OHTS has shown that a decrease in central corneal thickness is a risk factor for glaucomatous optic nerve damage since applanation tonometry tends to underesti-

mate the IOP when the cornea is thicker.^{8,42,43} We should begin to include measurement of central corneal thickness in the evaluation of children suspect of having glaucoma. Applanation tonometry is inaccurate if the cornea is either much thicker or much thinner than "normal."42-45 The normal central corneal thickness for an adult cornea is 0.554 + 0.022 mm.⁴⁵ Paysse has studied 198 eyes in 108 normal children and has found that values for central corneal thickness are similar to the adult population.^{46,47} In a study on the relationship of central corneal thickness to IOP, Muir, Jin, and Freedman found that the central cornea thickness of normal children used as controls was 0.559 ± 0.39 mm.⁴⁸ Thick corneas can lead to artificially high measurements of the intraocular pressure.⁴³ Muir, Jin, and Freedman have associated ocular hypertension with an increased central corneal thickness in children.⁴⁸ We have found this true in children with aphakia. We have measured the central corneal thickness in normal eyes and the aphakic eyes of children with cataracts and glaucoma (Table 2). We have found that this subset of aphakic eyes to have very thick corneas. The mean thickness for the fellow phakic eyes was 0.594 mm and for the aphakic eyes were 0.655 mm. Both of these values are well above the expected central corneal thickness for children. The thickened corneas can lead to inaccurate measurements of IOP and could explain the frequency of ocular hypertension in this subgroup. In a prospective study, Egbert, Wright, Dahlhauser, et al found that, of 62 children who had bilateral cataract surgery, 4.5% had glaucoma and 45% had ocular hypertension. After removal of unilateral cataracts, glaucoma was present in 12.5% of eyes and ocular hypertension was found in 32% of eyes.⁴⁹ John W. Simon, MD, has made similar observations (John W. Simon, personal communication).

With prolonged increased IOP, we have observed that the scleral canal in young children undergoes symmetric enlargement. In eyes of older children, the internal rim of the optic nerve develops increased expansion along the vertical axis of the optic nerve as is seen in adults. The pattern of associated loss of visual field using Goldmann perimetry parallels that of adults, with changes in the arcuate area followed by nasal field loss, and with progression, loss to a remaining temporal island of vision.⁵⁰ Use of automated perimetry is difficult in children under 8 years of age.⁵¹ When possible, however, this is the preferred method to use. We have been able to obtain quality-automated perimetry in most cooperative children with steady fixation starting at age 9 or 10 years of age.

In the last decade, measurement of the nerve fiber layer with optical coherent tomography (OCT, Carl Zeiss Meditec, Inc., Dublin, CA) and Heidelberg retinal tomography (HRT, Heidelberg Engineering, GmbH, Dossenheim, Germany) have provided a capability of detecting glaucoma damage to the nerve fiber layer before it is detected on perimetry.⁵²⁻⁵⁷ Children can cooperate in these studies when they are age 10 and older. Normative values for children are being established. The reproducibility and standardization of the technique need to be established.⁵⁸ Ultrasound biomicroscope evaluations of the opaque anterior segment are available, but this author has not found this technology helpful in assessing glaucoma in children.⁵⁹ On the other hand, the use of loupes and a handheld slit-beam projector developed by David Walton, MD, has provided an excellent means of assessing the filtration angle and the depth of the chamber in children.

Traditional comprehensive evaluations are conducted under anesthesia. We usually obtain pressure readings with the Perkins applanation tonometers (Keeler, London, UK), the Tono Pen, and the Schiotz tonometers. Jaafar and Kazi have shown that some young and uncooperative children can be safely sedated with chlorohydrate without influencing the IOP.⁶⁰

Treatment: Medical

Medical treatment of glaucoma includes use of oral and topical pressure-lowering medications. Over the last 30 years, effective agents have been introduced, including nonselective and selective beta-blocking agents, prostaglandin analogs, topical carbonic anhydrase preparations, and alpha-agonists.⁶¹⁻⁶⁴ Most medications we use are not approved for use in children. The drugs of first choice are a beta-blocking agent such as Timolol Maleate 0.25 or 0.5%, administered twice a day. Alternatively, a prostaglandin analog such as bimatoprost, travaprost, or latanoprost can be used. These are usually used once a day in the evening. Acetazolamide 5 to 10 mg/Kg orally each day, or its topical form, dorzolamide or brinzolamide, used twice daily, are helpful supplements to lower the intraocular pressure. Drug combinations are available for convenience.⁶³

Medications must be used with caution in children. The beta-blocking agents may have cardiovascular effects and may aggravate asthma. The safety of topical brimonidine, an alpha II agonist, in young children is a concern. Enyedi and Freedman have reported bradycardia, hypotension, and difficulty arousing some children and extreme fatigue after receiving Alphagan (Allergan, Irvine, CA).⁶⁴ Although effective, this agent should only be used with caution in older children, if at all. Prostaglandin analogs may cause disruption of the blood aqueous barrier, cystoid macular edema, and changes in the color of the iris and skin.^{65,66} Oral preparations of carbonic anhydrase inhibitors have been associated with potassium loss, which may become a problem with use for prolonged periods, or when used in conjunction with oral corticosteroids. Carbonic anhydrase inhibitors can also cause hematopoietic toxicity and aplastic anemia.^{67,68} When these agents are used over time, appropriate monitoring of the blood count and serum potassium should be considered.

Treatment: Surgical

Surgical treatment of glaucoma has evolved over the past three decades. The use of guarded filtration, the trabeculectomy operation, has had only fair success in children.⁶⁹⁻⁷² After introduction of the guarded filtration procedure, it was quickly adopted to treat refractory glaucoma in children. Initial reports were not encouraging.⁶⁹ Within weeks to months, the initial success is often lost with reduction of the size of the filtration bleb and closure of the internal scleral ostium. Cataracts can form as a result of the operation.⁷³ Gressel, Heuer, and Parrish have reported success in young patients, but only 33% of the patients had developmental glaucoma.⁷⁴ Sturmer, Broadway, and Hitchings reported use of a trabeculectomy in a "young" population; however, the youngest patient in this series was 11 years old.⁷⁵ Others have used trabeculotomy or have combined trabeculotomy with a trabeculectomy procedure with lasting and satisfactory control of the IOP.^{16,17,76}

Around 1990, the use of supplemental antimetabolites combined with filtering procedures was introduced.77-81 These agents provided suppression of the fibrotic response and improved the success of filtration.⁸² The need for performing frequent (daily) subconjunctival injections of 5-fluorouracil was a drawback. The use of a single application of mitomycin-C (MMC), applied on the sclera at the time of the procedure, was quickly accepted. Mitomycin-C has increased the duration and success of the filtration procedure. Overfiltration, thin or leaking blebs and endophthalmitis have been some concerning complications reported following use of MMC.83-94 With mitomycin-C, bleb infection rates have been as high as 8%.⁸⁸ In another report, the risk for endophthalmitis was 2.1% and the risk for infection was greater if the filter was placed at the inferior limbus rather than at the superior limbus.⁹¹ Even with these risks, these procedures have permitted control of the intraocular pressure in the eyes of children with complicated forms of glaucoma.

Others have favored use of tubes inserted into the anterior or posterior chamber that shunt aqueous to plates that are sutured to the sclera near the equator of the globe.⁹⁵⁻¹⁰⁹ Some shunts have pressure-sensitive valves to reduce hypotony following insertion. Aqueous shunts are relatively effective for treating infants with recalcitrant glaucoma.¹⁰⁶A comparison of the mitomycin-C-enhanced

filters to unenhanced tube to plate-shunts showed the aqueous shunt devices had a significantly greater success for control of glaucoma during the first 2 years of life.¹⁰⁶ Wilson, Mendis, Smith, et al¹⁰³ reported lower IOP levels in adults with the trabeculectomy procedure when compared with the Ahmed valve implant (New World Medical, Inc., Ranchero Cucamonga, CA) in adults. The plate implants appear to have decreasing effect with time.^{100,104,110,111} We have also observed this. Many of our implants begin to fail after 3 to 5 years. A cystic cavity forms around the plate and the pressure begins to rise. Hypotony, infection, hemorrhage, and retinal detachment complicate both the trabeculectomy supplemented with MMC and the tube to plate-shunt procedures.^{92,100,105,106}

The goniotomy procedure will be discussed later in the section on primary infantile glaucoma. The goniotomy operation is principally used to treat infantile glaucoma. It has also been used to prophylactically treat eyes with aniridia,¹¹² and glaucoma related to uveitis in children.¹¹³

There will be eyes that will not have a lasting satisfactory pressure response to medical treatment or the procedures designed to filter or to shunt the aqueous from the eye. In these situations, the ciliary body is incrementally ablated. This has been performed with transscleral cyclocryotherapy applied to the conjunctiva overlying the ciliary body.¹¹⁴⁻¹¹⁶ The use of the diode laser and the continuousmode ND:YAG laser can also be used to accomplish this in a less traumatic, and less painful, manner.117-120 These procedures are performed without direct visualization of the treated ciliary processes. The ciliary processes can be treated with direct visualization by endocyclophotocoagulation.^{121,122} This procedure requires incision near the limbus to introduce the endoscope and photocoagulator. With all ablative procedures, hypotony and insufficient effect are common complications. Eyes will frequently require retreatment.

Primary Infantile Glaucoma

The incidence of primary infantile glaucoma is 1:10,000 to 20,000 live births in Western countries and as high as 1:2500 in the Middle East. Eighty percent of affected children develop signs of glaucoma within the first year of life.

Theories for the mechanism causing this form of glaucoma have evolved. The presence of a nonpermeable "Barkan" or translucent membrane covering the trabecular meshwork and the anterior mesodermal cleavage defects has been reassessed.¹²³⁻¹²⁹ Ten eyes of children with infantile glaucoma were studied and compared with 40 normal infant eyes. Schlemm's canal was present in all specimens, but in the eyes with glaucoma, there were decreased vacuoles adjacent to the wall of the canal. The insertion of the anterior ciliary body and iris sometimes overlapped the trabecular meshwork. The transparent sheet of tissue that was overlying the filtration angle was found by electron microscopy to be a thickened layer of normally perforated uveal meshwork. There are thickened trabecular beams and the iris has traction on it produced by these trabecular beams.¹²⁹ This traction prevented the normal posterior migration of the ciliary body and the iris root. This was corrected by the goniotomy procedure. Tawara and Inomata offer an alternative explanation for elevation of the IOP in eyes with primary infantile glaucoma. Their observations, with light and electron microscopy, suggested that the thick and compact tissue observed in the trabecular meshwork was associated with immature development and they asserted that this may be one of the primary causes of increased IOP.¹³⁰

Any infant with epiphora, blepharospasm, light aversion, and an enlarging cornea associated with Haab striae and optic nerve cupping should be considered as having primary infantile glaucoma. Wallace and Plager have provided us with age-adjusted horizontal corneal diameter values which should be used when evaluating children.¹³¹ Optic nerve cupping may occur early and is reversible.^{38,39,132} Myopia of 3 D or more occurs in two-thirds of the eyes and 24% have 2 D or more of astigmatic correction.^{133,134} Costenbader and Kwitko, in a review of 77 eyes with congenital glaucoma, suggested a separate classification for eyes that have glaucoma diagnosed in the nursery.²⁷ This subclassification is justified, as the eyes of children who are diagnosed in the nursery require twice the number of procedures when compared with "older children" who were diagnosed between 5 days to 36 months.

I have had the opportunity to follow some children with a corneal haze for a week or two who then have had resolution of corneal cloudiness. These children were later diagnosed as having primary infantile glaucoma. The cloudiness of the cornea in some children may occur in cycles and may be accompanied with fluctuations in the IOP. With elevation of the IOP, breaks in Descemet's membrane occur permitting aqueous to enter the stroma of the cornea causing hydrops. This is accompanied by a mild inflammatory response and a subsequent decrease in the intraocular pressure. The break or breaks in Descemet's membrane leave a scroll of Descemet's membrane or Haab striae. When Descemet's becomes continuous again, the aqueous barrier is reestablished, and the hydrops clears. If measured, the IOP either may be normal or will return to an increased level.

Treatment of primary infantile glaucoma is surgical. Medications are used to control pressure and to clear the cornea in preparation for surgery. Surgical treatment includes a goniotomy, trabeculotomy, or trabeculectomy, or a combination of these procedures.

The goniotomy procedure used to treat primary infantile glaucoma in children was initially used to treat adults with primary open-angle glaucoma. The trabecular tissue, just below Schwalbe's line, is incised to increase facility of outflow and decrease the intraocular pressure. Several authors have advocated goniotomy for treatment of infantile glaucoma.¹³⁵⁻¹⁴⁵ Goniotomy has a success rate of 94% in the series by Hoskins, Shaffer, and Hetherington.¹⁴⁴ Trabeculotomy ab externo, using a Harms' probe (Katina products, Denville, NJ), has been proposed by Allen and Burian and Harms and Dannheim and has been advocated by McPherson and others¹⁴⁶⁻¹⁵⁵ for treatment of primary infantile glaucoma. Trabeculotomy is also the procedure of choice if the angle structures are not sufficiently visible to perform a goniotomy. A long-term (9.5 years mean follow-up) study of patients treated with trabeculotomy for infantile glaucoma showed that 59.5% of eyes achieved a visual acuity of 6/12 (20/40) or better.¹⁵⁵

Beck and Lynch have used 6-O Prolene (Ethicon, New Brunswick, NJ) introduced circumferentially into Schlemm's canal for 360 degrees and then pulled centrally to perform a trabeculotomy.^{156,157} This procedure was found to have a slightly better outcome than goniotomy in the Atlanta population.^{156,157} Goniosurgery has been used successfully to treat glaucoma-complicated childhood uveitis.¹¹³ The Nd:YAG laser has been used to perform angle surgery, but the technique has not had wide acceptance.^{158,159}

Success in treatment of primary infantile glaucoma will be determined by the age at onset and the ability to deliver a safe and effective procedure. The earlier the onset of the glaucoma, the more difficult it is to control.^{27,143} Schaffer studied 577 consecutive goniotomies. Control of the IOP had a success rate of only 30% if the glaucoma was present at birth or after age 2 years. The success of the goniotomy procedure increased to 94% if the eye was treated between 1 month and 2 years.¹⁴³ Haas recorded a 77% cure rate; failure results from the extent of the deformity of angle structures and individual patient characteristics.^{135,160}

When control is successful, the visual outcome can be good.¹⁶¹⁻¹⁶⁹ Morgan, Black, Ellis, et al reported 58% of their patients had 6/15 or better visual acuity.¹⁶⁶ Taylor, Ainsworth, Evans, et al reported that of 117 patients studied over 20 years, 48% had 6/12 or better of visual acuity.¹⁶² Trabeculectomy can produce similar results. O'Reilly, Lanigan, and O'Keeffe reported excellent results with trabeculectomy for infantile glaucoma¹⁶⁵; 83% of their patients achieved 6/12 (20/40) or better visual acuity.

Vision loss is often due to amblyopia. Barkan suggested that the vision loss could be attributed to corneal scars and irregularities, optic nerve defects, and amblyopia.¹³⁹ Richardson, Ferguson, and Schaffer,¹⁶¹ Clothier, Rice, Dobinson, et al,¹³⁴ and Rice¹⁶⁷ suggested that amblyopia may be the most important and treatable cause for decreased acuity. Morin and Bryars attributed damage to the optic nerve as the cause for loss of vision.¹⁶⁹ Biglan and Hiles¹⁶⁴ and Kushner¹⁶⁸ reported successful treatment of amblyopia in children with infantile glaucoma. It is not surprising that amblyopia is common. Refractive errors differ by 3 or more diopters in two-thirds of the patients and 24% have 2 D or more of astigmatism.⁵⁰

Even when effectively treated by goniotomy, children may develop recurrent pressure elevations later in childhood or early adulthood. Following successful treatment, Broughton and Parks found that 7 of 34 eyes had an increase in IOP over the ensuing 5 years.¹⁴² Haas had a recurrence rate averaging 18%.¹⁶⁰ Following a review of our patients with infantile glaucoma who were successfully treated with goniotomy, no patient redeveloped an increased IOP after 2 years of age.

Aphakic Glaucoma

Aphakic glaucoma is one of our most difficult management problems. Following removal of a cataract and successful rehabilitation of the eye, glaucoma emerges years later and will threaten vision.¹⁷⁰⁻¹⁹² The onset, results of treatment, and conclusions about prevention will depend on the condition that has caused the cataract, the type of opacity, the size of the cornea, the timing of the surgery, and the frequency of additional surgical procedures. Some earlier studies of this problem have studied children and eyes with a mixture of conditions associated with cataracts that will also develop glaucoma. Conditions such as Lowe syndrome, aniridia, and trauma frequently have coexistence of cataracts and glaucoma. The mechanism for glaucoma may be specific to the condition. It is only by studying eyes that have "uncomplicated aphakia" that we can learn more about the cause or causes for this form of glaucoma.

The age at onset of pediatric aphakic glaucoma vary. Chandler¹⁷⁰ and Phelps and Arafat¹⁷¹ were some of the first authors to call our attention to this problem. Simon, Mehta, Simmons, et al have studied the incidence and have found that 24% of patients developed glaucoma 6.8 years after cataract surgery. This rate increased to 41% if those with less than a 5-year follow-up were excluded.¹⁷⁷ Chrousos, Parks, and O'Neill reported a 6% incidence of chronic glaucoma with a mean follow-up of 5.5 years.¹⁷³ Magnusson, Abrahamsson, and Sjostrand studied Swedish children born with cataracts and found a 12% incidence of aphakic glaucoma. This figure represents a true incidence of this condition since the study was conducted in a fixed geographic location with centralized data collection.¹⁸⁶ In this study, children who had cataract surgery were followed for a mean of 9.6 years. Early cataract surgery and microphthalmos were found to be risk factors for glaucoma. Keech, Tongue, and Scott found an incidence of glaucoma of 11%. Surgery within the first 2 months of life was found to be a risk factor.¹⁷⁴ Keech, in a later study, found a prevalence of glaucoma of 32% if cataracts were present and removed early in life, and followed for a mean of 7 years.¹⁸³ The prevalence of aphakic glaucoma was increased if the corneal diameter is small and the cataract type is nuclear.^{131,178} Parks, Johnson, and Reed found a 32% prevalence of glaucoma when these findings are present.¹⁷⁸ In a study of the effect that a reduced corneal diameter has on the risk for developing aphakic glaucoma, Wallace and Plager found 94% of eyes with aphakic glaucoma had age-adjusted microcornea.¹³¹

It is the removal of the cataract that permits glaucoma to develop. In a study of 41 patients (58 eyes) who had cataracts present before 2.5 years of age that were not removed, Mori, Keech, and Scott found no evidence of either open-angle glaucoma or ocular hypertension.¹⁸⁵ In this study, only two eyes with persistent hyperplastic primary vitreous (PHPV) developed angle closure glaucoma. Another critical observation was made by Simon and associates. They reported a patient that had bilateral cataracts and had surgery only on one eye. A pressure of 50 mm Hg was noted in this eye. The fellow, unoperated eye has had normal pressures consistently. Children with bilateral cataracts do not always develop glaucoma when both eyes receive cataract surgery. Chen, Walton, and Bhatia reported 30 patients with bilateral lensectomy but aphakic glaucoma in only one eye.¹⁸⁷

Under a separate protocol, we studied 37 eyes in 24 children who had cataracts. We excluded trauma and other conditions that may be associated with glaucoma. All cataracts were documented before the first year of life and removed before age 5. Ninety-two percent of cataracts were removed before 1 year of age and 27% were removed before 1 month of age. The median age at cataract removal was 3.4 months.

Pattern of Onset and Type of Aphakic Glaucoma

We found a bimodel pattern of onset for aphakic glaucoma (Figure 1). Mills and Robb have made similar observations.¹⁷⁹ It is important to recognize this since both the mechanism causing the glaucoma and its treatment are different within these two subgroups. The first onset peak is noticed within the first weeks to months following cataract surgery. This early-onset glaucoma is frequently associated with pupillary block, shallowing of the anterior chamber, and angle closure.^{172,175} We have found eves with microcornea and those with retained lens material and eyes in which an intraocular lens haptic was placed in the ciliary sulcus to be at risk for early-onset, angle closure glaucoma. Failure to perform an iridectomy puts the eye at risk for this complication. Our observations are in agreement with Mills and Robb that the newer surgical instruments that provide us with better removal of lens cortex do not completely prevent this problem.¹⁷⁹ This form of glaucoma requires prompt surgical intervention to correct goniosynecchiae and to reestablish the chamber. Angle closure glaucoma can occur several years later. Simon, Mehta, Simmons, et al reported an aphakic eye that developed angle closure glaucoma more than 69 months following cataract removal.¹⁷⁷

The second form of glaucoma has an onset that is delayed and is associated with microcornea, nuclear cataracts, early surgery, and a failure of the filtration angle to develop an angle recess with an adult configuration.¹⁸⁰ On gonioscopy, these eyes show an open-angle configuration with a flat iris insertion, an indistinct scleral spur, and uveal scleral meshwork. The trabecular meshwork may

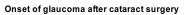

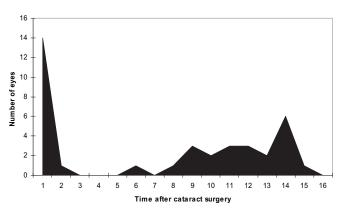

FIG 1. Onset of glaucoma after cataract surgery.

contain pigment and it may be difficult to identify structures within the filtration angle. $^{180}\,$

The age of onset of delayed-onset, open-angle glaucoma may occur years following the cataract.¹⁸¹ Asrani and Wilensky reported an average interval between cataract surgery and the onset of open-angle glaucoma of 12.2 years. One patient developed glaucoma 32 years after surgery. Phelps and Arafat reported a patient with openangle glaucoma occurring 45 years after cataract surgery in childhood.¹⁷¹ It is clear that we must persist in following children who have had cataract surgery throughout their lives.

Delayed-onset open-angle glaucoma is uncommon when a lens implant has been used.¹⁹¹ Asrani, Freedman, Hasselblad, et al, in a meta-analysis of 377 eves with primary lens implantation, found only one eye with openangle glaucoma. They have suggested that when a primary IOL is used, there is a reduced incidence of delayed-onset glaucoma. This may be a function of eye selection for an IOL. Two risk factors for glaucoma have been avoided. Implants are infrequently placed in eyes with microcornea, and the surgery in this study was relatively delayed (mean age at surgery 5.06 years).¹⁹¹ We, however, have made similar observations in our children who have had cataract surgery and a primary implant. In our patients who developed glaucoma following implants, all had anterior chamber lens placement or placement of the lens haptic in the ciliary sulcus. No patient in our series developed delayedonset glaucoma and had a primary implant placed within the capsule bag. Brady-McCreery, Atkinson, Kelty, et al found no glaucoma in a series of 45 eyes with posterior chamber IOLs.¹⁹² Aphakic glaucoma occurs many years after cataract removal. It may be that the follow-up is insufficient to see the delayed onset of glaucoma. In the infant aphakia treatment study, preliminary results showed that 2 of 12 eyes developed glaucoma.¹⁹³

The causes for delayed-onset, open-angle glaucoma remain unclear. It is clear that removal of the cataract places the eye at risk for glaucoma.¹⁸⁵ As to why this occurs, however, remains illusive. Children with bilateral cataracts who have had one of the cataracts removed; that eye developed glaucoma, whereas the fellow eye did not.^{131,187} Several authors^{174,177,182} have noted that cataract surgery performed early in life, within the first month or even within the first year of life, has a higher risk for development of open-angle glaucoma. Rabiah has noted no difference in the risk whether the surgery is performed at 2 months or at 9 months.¹⁹⁰

It may be that the absence of the lens early in life alters or causes an arrest in development of the filtration angle, or it may be a lack of accommodation and pull of the ciliary muscles on the trabecular meshwork that in some way permits the meshwork to become compact and dysfunctional.¹⁹⁴⁻¹⁹⁷ It may be that some substance or "cytokine" may diffuse from the posterior eye into the anterior chamber and change the facility of outflow of the eyes.¹⁸⁸⁻¹⁹¹ Because of the late onset occurring five or more years following the cataract surgery, it is not likely that inflammation, use of postoperative corticosteroids, or any other portion of the cataract surgery is the cause of this problem.

Control of delayed-onset, open-angle glaucoma is often possible with one or two topical medications and sometimes surgery. In our series, we found that surgery was needed to manage glaucoma in 6 of the 22 eyes (27%) with delayed-onset open-angle glaucoma. Chen, Walton, and Bhatia found that 57% of eyes required surgery.¹⁸⁷ Taylor, Ainsworth, Evans, et al noted that 50% of eyes with aphakic glaucoma required surgery.¹⁶² Asrani and Wilensky found that they could control the pressure with medication alone in 63.6% of eyes.¹⁸¹ When surgery is required, initial treatment includes use of a guarded filtration procedure with or without MMC or insertion of a tube to plate-shunt. Some eyes will resist these treatments and will require cycloablation procedures.

In delayed-onset glaucoma, we found visual acuity of 6/12 (20/40) or better in only 5 of 37 (13%) eyes. Chen, Walton, and Bhatia found that only 10% of their eyes had this level of acuity; 76% had 6/30 (20/200) or worse.¹⁸⁷ Many children with aphakic glaucoma have deprivation, strabismic, and refractive amblyopia. Amblyopia, nystagmus, and difficulty in maintaining a clear visual axis are frequently the cause of poor visual outcomes.

Current recommendations for performing cataract surgery at a very young age should be reassessed. Early surgery and prompt rehabilitation are necessary to achieve good vision and binocular function.¹⁹⁸⁻²⁰² Cataracts should be removed before 17 weeks of life and preferably before 2 or 3 months of age to achieve the best chance for good visual acuity and binocular function.¹⁹⁸⁻²⁰² Early surgery is important for visual development but at the same time it is a risk factor for developing delayed-onset glaucoma. The incidence of glaucoma is correspondingly high, ranging from 6 to 31%. Once glaucoma occurs, visual acuity is 6/12 (20/40) or better only 10% of the time or less, and many eyes have visual acuity less than 6/30 (20/200). Several studies have identified early cataract removal as a risk factor,^{174,179,187,189,190} and consideration should be given to delaying surgery until 4 to 5 weeks of age, especially in eyes that have nuclear cataracts and microcornea. We currently perform cataract surgery in patients with bilateral complete cataracts after the third week of life but before the fifth or sixth week. Others have made similar recommendations.¹⁸⁹

Visual Function as a Function of Control of IOP

We have studied the visual acuity, optic nerve changes, and visual fields for 30 years for children with glaucoma that was diagnosed before age 16 years. Our goal was to test the hypothesis that maintenance of the intraocular pressure at 19 mm Hg or less over time prevents damage to the optic nerve and loss of vision and visual field in children with glaucoma. We used four classifications for glaucoma: primary infantile glaucoma, aphakic glaucoma, secondary glaucoma, and syndrome-associated glaucoma.

Visual acuity was determined with best optical correction in place by age-appropriate tests beginning with the quality of fixation, Allen cards, the Sheridan–Gardner test, and Snellen acuity. The best-corrected visual acuity was recorded for the initial visit. As age and cooperation permitted, values for representative optic nerve cupping, the best-corrected visual acuity, and factors that influence it were collected at ages 6, 12, 18, and 24 years for each child. Visual acuity was considered "good" if the best-corrected visual acuity was 6/6 to 6/12 (20/20 to 20/40), "fair" if it ranged from 6/15 to 6/30 (20/50 to 20/100), and "poor" if it was 6/60 (20/200) or worse.

At the most recent visit, the best-corrected visual acuity was recorded for each patient. At this visit, for all eyes that had visual acuity of less than 6/12, a judgment was made on the cause or causes for the decreased vision.

The IOP was considered to be in "good control" if it was 19 mm Hg or less and was considered to be in "poor control" if it was 20 mm Hg or more. To assess the effect that IOP control had over time, the IOP measurements that were "good" were divided by the total number of IOP measurements for each eye throughout the entire follow-up period. These values were expressed as "percentage of IOP with good control" for each eye throughout the follow-up period for each eye.

The level of visual acuity at the most recent visit was correlated with the type of glaucoma and the percentage of IOP measurements that were "good" (19 mm Hg or less). The percentage of visits with "good" IOP control over the follow-up period was also correlated with changes in the C/D ratio.

The optic nerve cup-to-disk (C/D) ratio was recorded at the initial examination and at most follow-up visits. Representative values for the optic nerve cup-to-disk ratio were recorded for each 6-year interval during follow-up.

Visual field tests included automated (Humphrey) and manual techniques (Goldmann). Of the 126 patients, 33 had

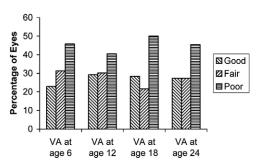

FIG 2. Percentage of eyes that had good, fair, and poor visual acuity at each 6-year interval.

visual fields performed at one time during the follow-up period. Each visual field was reviewed and compared with other visual fields for quality, consistency, and time interval between tests. Patients' tests for visual field were excluded if they had poor fixation, lack of cooperation, nystagmus, or if the field was of poor quality due to age. The visual fields were compared with the type of glaucoma, stability of visual acuity, the percentage of good IOP measurements, and the progression or regression of the optic nerve cup.

This study included 204 eyes of 126 patients with childhood glaucoma: 52 eyes had primary infantile glaucoma; 40 eyes had aphakic glaucoma; 69 eyes had syndromeassociated glaucoma; and 43 eyes had secondary glaucoma.

Visual acuity for this population showed that between 25 and 30% of all eyes with glaucoma would have "good" visual acuity, a level of visual function that would permit operation of a motor vehicle. The percentage of eyes with glaucoma, at each 6-year interval having good vision, remained stable for each of the four 6-year periods (Figures 2 and 3). On the other hand, glaucoma has a devastating impact on the vision of affected eyes. Almost half of the eyes affected become legally blind. Eyes with primary infantile glaucoma had the best visual acuity, and those with aphakic glaucoma had the worst (Figure 3).

At 6 years of age 22% of eyes had good, 31% had fair, and 45% had poor visual acuity. At 12 years of age 29% of eyes had good, 30% had fair, and 40.5% had poor visual acuity. At 18 years of age 28% of eyes had good, 21% had fair, and 50% had poor visual acuity. At 24 years of age 27% of eyes had good, 27% had fair, and 45% had poor vision. Visual acuity remained stable throughout the follow-up period.

We recorded the visual acuity at the most recent visit and compared it to the percentage of "good" (19 mm Hg or less) pressure readings throughout the study period. A weak correlation of good acuity and "good" IOP control (Pearson correlation analysis (r = -0.341)) was present. Glaucoma impacts the visual field in the early phases. Central vision is reduced only in the late advanced stages of the disease.

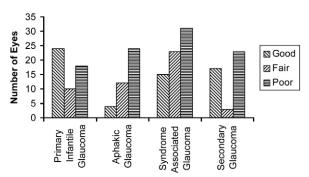

FIG 3. Most recent visual acuity values for each eye for each glaucoma category.

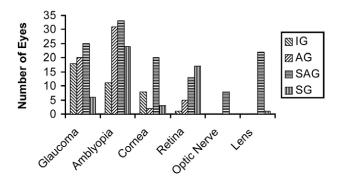

FIG 4. Causes of decreased visual acuity in eyes with "poor" (6/60 or worse) visual acuity (IG: primary infantile glaucoma; AG: aphakic glaucoma; SAG: syndrome associated glaucoma; SG: secondary glaucoma).

The reason for decreased visual acuity in eyes with visual acuity less than 6/12 (20/40) at the most recent examination in each glaucoma group is shown in Figure 4. Not every but some patients with decreased visual acuity had more than one reason for decreased acuity. Of eyes with decreased final vision, 96 (47%) had amblyopia as a cause, 65 (32%) had glaucoma, 36 (18%) had retinal problems, 31 (15%) had corneal defects, 23 (11%) had problems related to lens, and 8 (4%) had optic nerve disorders not associated with glaucoma.

Eyes with good IOP control should have a stable or a reduction in the C/D ratio. We attempted to identify an intersection point between good IOP control and stability of the C/D ratio to be able to say that, if IOP is controlled to this degree, one can achieve stabile optic nerve C/D ratios. This intersection point in our study was near 80%. It is inferred from this that if the IOP is 19 mm Hg or less on 80% of the determinations during the follow-up period, it is likely that there will be no change in the optic nerve C/D ratio.

Eight patients had frequently performed, high-quality, consistent visual fields over a time interval ranging from 3 to 15 years. All but one patient had bilateral glaucoma (15 eyes). The visual fields were stable in all but one patient. In

this patient, the eye with aphakic glaucoma was difficult to control and had progressive loss of visual field. Seven eyes had their IOP 19 mm Hg or less ("good") for 70% of the time throughout the study, and none of these eyes lost visual field. Of the eight remaining eyes, all but one (see patient referred to above) had stable visual fields, even though some eyes had a "good" pressure control only 45 to 60% of the time.

Regional Measures of Success

Are we making progress? Yes, we are! The Western Pennsylvania School for Blind Children has been in existence since 1887. Children who are blind in Western Pennsylvania have been referred for schooling at this facility. In recent years, there has been a movement to mainstream blind children with other school-age children, and this may alter the prevalence in the population to some degree. However, the pattern of blinding conditions over the past 115 years is remarkable.

Janet Simon, PhD, and I examined the principal ocular condition of each child in the school since 1887.²⁰³ We subdivided the top five most frequently occurring conditions into 10-year increments. We recognize that there was a variation in the ophthalmologist's capability in establishing a diagnosis in the early decades of the 20th century when compared with recent decades. There is also a change in the population with the tendency to "mainstream" children into their regional schools. These disclaimers considered, we examined the prevalence of glaucoma in this population. In the decades starting in the 1900s, the prevalence of blindness due to glaucoma ranges from 5.4 to 11.5% of the school population. In 1961 to 1970 it represented 5.3% of the population. During the years 1971 to 1980, one of the children in the institution had glaucoma as a source of blindness and in 1981 to 1990 only two children, 1.5%, were blind due to glaucoma. Between 1991 and the year 2000, no child in the school had the principal diagnosis of glaucoma. There have been only three children enrolled with blindness due to glaucoma in the past 30 years.

I believe that the institution's population reflects more effective treatment for glaucoma and treatment of children with cataracts and related complications. Starting in the late 1960s and early 1970s medical care had a significant effect on reducing the prevalence of glaucoma at this regional facility. Others have noted similar trends.²⁰⁴

We are at a juncture in time where we now have an improved understanding on the causes and treatment of glaucoma in children. New instrumentation is available for more accurate diagnosis and to provide the ophthalmologist with better metrics to follow the course of this condition. Effective methods of treatment can now provide control of the intraocular pressure.

Existing classifications must be consolidated into a single standardized classification that is universally accepted. Data reporting needs to be standardized. New technology needs to be evaluated and tested for appropriateness, accuracy, and reproducibility in children. Concomitant with this, leadership must emerge to design prospective studies to answer questions about causation and outcome and to evaluate efficacy of treatment of glaucoma in children. It is only with this discipline that additional valuable information and answers will be forthcoming over the next several decades.

Feray Koc, MD, Sebnem Kargi, MD, and Janet Simon, PhD, assisted in retrieval of data; my wife, Barbara, and members of my practice group, John Davis, MD, Jane Hughes, MD, and Joseph Paviglianiti, MD, offered constructive suggestions and gave me protected time to prepare this presentation. John Simon and David Walton made several suggestions and comments at various intervals throughout this project.

References

- O'Neill JF. A brief biography. In: Costenbader FD, a tribute. Clinical proceedings. Children's Hospital National Medical Center. 1978;34:95-100.
- Parks MM, Frank D. Costenbader and the development of pediatric ophthalmology. In: Costenbader FD, a tribute. Clinical proceedings. Children's Hospital National Medical Center. 1978;34:101-5.
- 3. Collaborative normal-tension glaucoma study group. Comparison of glaucomatous progression between untreated patients with normal tension glaucoma and patients with therapeutically reduced intraocular pressures. Am J Ophthalmol 1998;126:487-97.
- The AGIS investigators. The advanced glaucoma intervention study (AGIS): 7. The relationship between control of intraocular pressure and visual field deterioration. Am J Ophthalmol 2000;130: 429-40.
- Heijl A, Leske MC, Bengtsson B, Hyman L, Bengtsson B, Hussein M, for the Early Manifest Glaucoma Trial Group. Reduction of intraocular pressure and glaucoma progression. Results from the early manifest glaucoma trial. Arch Ophthalmol 2002;120:1268-79.
- Weinreb RN, Friedman DS, Fechner RD, Cioffi GA, Coleman AL, Girkin CA, et al. Risk assessment in the management of patients with ocular hypertension. Am J Ophthalmol 2004;138:458-67.
- Gordon MO, Beiser JA, Brandt JD, Heuer DK, Higginbotham EJ, Johnson CA, et al for the Ocular Hypertensive Treatment Study Group. The ocular hypertension treatment study. Baseline factors that predict the onset of primary open-angle glaucoma. Arch Ophthalmol 2002;120:714-20.
- Kass MA, Heuer DK, Higginbotham EJ, Johnson CA, Keltner JL, Miller JP, et al for the Ocular Hypertension Treatment Study Group. The ocular hypertension treatment study. A randomized trial determines that topical ocular hypotensive medication delays or prevents the onset of primary open-angle glaucoma. Arch Ophthalmol 2002;120:701-13.
- 9. Lichter PR. Expectation from clinical trials. Results of the early manifest glaucoma trial. Arch Ophthalmol 2002;120:1371-2.
- Leske MC, Heijl A, Hussein M, Bengtwon B, Hyman L, Komaroff E, for the Early Manifest Glaucoma Trial Group. Factors for glaucoma progression and the effect of treatment. The early manifest glaucoma trial. Arch Ophthalmol 2003;121:48-56.
- Martinez-Bello C, Chauhan BC, Nicolela MT, McCormick TA, LeBlanc RP. Intraocular pressure and progression of glaucomatous visual field loss. Am J Ophthalmol 2000;129:302-8.
- 12. Palmberg P. Risk factors for glaucoma progression. Where does intraocular pressure fit in? Arch Ophthalmol 2001;119:897-8.
- Oliver JE, Hattenhauer MG, Herman D, Hodge DO, Kennedy R, Fang-Yen M, et al. Blindness and glaucoma: a comparison of patients progressing to blindness from glaucoma with patients maintaining vision. Am J Ophthalmol 2002;133:764-72.

- Niesel P, Flammer J. Correlations between intraocular pressure, visual field and visual acuity, based on 11 years of observations of treated chronic glaucomas. Int Ophthalmol 1980;3:31-5.
- Grant WM, Burke JF. Why do some people go blind from glaucoma? Ophthalmology 1982;89:991-8.
- Mandal AK, Gothwal VK, Bagga H, Nutheri R, Mansoori T. Outcome of surgery on infants younger than 1 month with congenital glaucoma. Ophthalmology 2003;110:1909-15.
- Mandal AK, Bhatia PG, Bhaskar A, Nutheti R. Long term surgical and visual outcomes in Indian children with developmental glaucoma operated on within 6 months of birth. Ophthalmology 2004; 111:283-90.
- Hoskins, HD, Schaffer, RN. Evaluation techniques for congenital glaucomas. J Pediatr Ophthalmol Strabismus 1971;8:81-7.
- Hoskins HD, Kass M. Developmental and childhood glaucoma. In: Hoskins HD, Kass M, editors. Becker and Schaffer's diagnosis and therapy of the glaucomas. St. Louis (MO): CV Mosby Co.;1989. chapter 21, p. 355-403.
- Hoskins HD, Hetherington J, Schaffer RN, Welling AM. Developmental glaucomas: diagnosis and classification. In: Symposium on glaucoma, Transactions of the New Orleans Academy of Ophthalmology. St. Louis (MO): Mosby; 1975. p. 194-7.
- deLuise VP, Anderson DR. Primary infantile glaucoma (congenital glaucoma) review. Surv Ophthalmol 1983;29:1-19.
- Hoskins HD, Schafer RN, Hetherington J. Anatomical classification of the developmental glaucomas. Arch Ophthalmol 1984;102: 1331-6.
- Beck AD. Diagnosis and management of pediatric glaucoma. Ophthalmol Clin N Am 2001;14:501-12.
- Pickering TD, Wong PC, Dickens CJ, Hoskins HD. The developmental glaucomas in Duane's clinical ophthalmology. In: Tasman W, Jaeger EA, editors. Philadelphia (PA): Lippincott Williams Wilkins; 2004 Vol 3;51:p. 1-18.
- Papadopoulos M, Khaw PT. Childhood glaucoma in pediatric ophthalmology and strabismus. In: Taylor DSI, Hoyt CS, editors. Edinburgh: Elsevier; Vol. 48, 2005. p. 458-71.
- Freedman SF, Walton DS. Glaucoma in infants and children. In: Nelson LB, Olitsky SE editors. Harley's pediatric ophthalmology, ed 5. Philadelphia (PA): Lippincott Williams Wilkins; 2005. p. 285-304.
- Costenbader FD, Kwitko ML. Congenital glaucoma. An analysis of seventy-seven consecutive eyes. J Pediatr Ophthalmol 1967;4:9-15.
- Sullivan TJ, Clarke MP, Morin DJ. The ocular manifestations of the Sturge-Weber syndrome. J Pediatr Ophthalmol Strabismus 1992;29:349-56.
- Ohji M, Kinoshita S, Ohmi E, Kuwayama Y. Marked intraocular pressure response to instillation of corticosteroids in children. Am J Ophthalmol 1991;112:450-4.
- Schaffer RN. Genetics and the congenital glaucomas. XXI Edward Jackson Memorial Lecture. Am J Ophthalmol 1965;60:981-94.
- Merin S, Morin D. Heredity of congenital glaucoma. Br J Ophthalmol 1972;56:414-7.
- Alward WM. Axenfeld-Rieger syndrome in the age of molecular genetics. Am J Ophthalmol 2000;130:107-15.
- Churchill AJ, Hanson IM, Markhan AF. Prenatal diagnosis of aniridia. Ophthalmology 2000;107:1153-6.
- Cibis GW, Walton DS. Congenital pupillary iris-lens membrane with goniodysgenesis. J AAPOS 2004;8:378-83.
- Parks MM, in discussion of Morin DJ, Coughlin WR. Corneal changes in primary congenital glaucoma. Trans Am Ophthalmol Soc 1980;78:129-30.
- David R, Zangwill LM, Tessler Z, Yassur Y. The correlation between intraocular pressure and refractive status. Arch Ophthalmol 1985;103:1812-5.
- Egbert JE, Kushner BJ. Excessive loss of hyperopia, a presenting sign of juvenile aphakic glaucoma. Arch Ophthalmol 1990;108: 1257-9.

- Richardson KT, Schaffer RN. Optic nerve cupping in congenital glaucoma. Am J Ophthalmol 1966;62:507-9.
- Quigley HA. The pathogenesis of reversible cupping in congenital glaucoma. Am J Ophthalmol 1977;84:358-70.
- Quigley HA. Childhood glaucoma. Results with trabeculotomy and study of reversible cupping. Ophthalmology 1982;89:219-6.
- Chaturvedi N, Hedley-Whyte T, Dreyer EB. Lateral geniculate nucleus in glaucoma. Am J Ophthalmol 1993;116:182-8.
- Whitacre MM, Stein R. Sources of error with use of Goldmanntype tonometers. Surv Ophthalmol 1993;38:1-30.
- Argus WA. Ocular hypertension and central corneal thickness. Ophthalmology 1995;102:1820-12.
- 44. Herndon LW, Choudhri SM, Cox T, Damji KF, Shields MB, Allingham RR. Central corneal thickness in normal and glaucomatous, and ocular hypertensive eyes. Arch Ophthalmol 1997;115: 1137-41.
- Shih CY, Graff JS, Trokel SL, Tsai JC. Clinical significance of central corneal thickness in the management of glaucoma. Arch Ophthalmol 2004;122:1270-5.
- Paysse E. Photorefractive keratectomy for anisometropic amblyopia in children. Trans Am Ophthalmol Soc 2004;102:341-72.
- Hussein MA, Paysse EA, Bell NP, Coats DK, Brady-McCreery KM, Koch DD, et al. Corneal thickness in children. Am J Ophthalmol 2004;138:744-8.
- Muir KW, Jin J, Freedman SF. Central corneal thickness and its relationship to intraocular pressure in children. Ophthalmology 2004;111:2220-3.
- Egbert JE, Wright MM, Dahlhauser KF, Keithahn MA, Letson RD, Summers GC. A prospective study of ocular hypertension and glaucoma after pediatric cataract surgery. Ophthalmology 1995; 102:1098-101.
- Robin AL, Quigley HA, Pollock IH, Maumenee AE, Maumenee IH. An analysis of visual acuity, visual fields and disc cupping in childhood glaucoma. Am J Ophthalmol 1979;88:847-58.
- Bllumenthal EZ, Haddad A, Horani A, Anteby I. The reliability of frequency-doubling perimetery in young children. Ophthalmology 2004;111:435-9.
- 52. Zangwill LM, Bowd C, Berry CC. Discriminating between normal and glaucomatous eyes using the Heidelberg retina tomograph, GDx nerve fiber analyzer and optical coherence tomograph. Arch Ophthalmol 2001;119:985-3.
- Hertzmark E, Hee MR, Wilkins JR, Coker JG, Puliafito CA, Fujimoto JG, Swanson EA. Reproducibility of nerve fiber layer thickness measurements using optical coherence tomography. Ophthalmology 1996;103:1889-98.
- Puliafito CA, Wong C, Pedut-Kloizman T, Lin CP, Hertzmark E, Izatt JA, Swanson EA, Fujimoto JG. Quantification of nerve fiber layer thickness in normal and glaucomatous eyes using optical coherence tomography. Arch Ophthalmol 1995;113:586-96.
- Gueddes V, Schuman JS, Hertzmark E. Optical coherence tomography measurement of the macular and nerve fiber layer thickness in normal and glaucomatous human eyes. Ophthalmology 2003;110: 177-89.
- Schuman, JS, Pedut-Kloizman T, Hertzmark E, et al. Reproducibility of nerve fiber layer thickness measurements using optical coherence tomography. Ophthalmology 1996;103:1889-98.
- Wolstein G, Paunescu LA, Ko TH, Fujimoto JG, Kowalevicz A, Hartl I, et al. Ultrahigh-resolution optical coherence tomography in glaucoma. Ophthalmology 2005;112:229-37.
- Hess DB, Asrani SG, Bhide MG, Enyedi LB, Freedman SF. Macular volume and retinal nerve fiber layer analysis of normal and glaucomatous eyes in children using optical coherence tomography. Am J Ophthalmol 2005;139:509-17.
- Dietlein TS, Engels BF, Jacoby PC, Krieglstein GK. Ultrasound biomicroscopic patterns after glaucoma surgery in congenital glaucoma. Ophthalmology 2000;107:1200-5.

- Jaafar MS, Kazi GA. Effect of oral chloral hydrate sedation on the intraocular pressure measurement. J Pediatr Ophthalmol Strabismus 1993;30:372-6.
- Hoskins HD, Hetherington J, Magee SD, Naukhin R, Mifliazzo CV. Clinical experience with Timolol in childhood glaucoma. Arch Ophthalmol 1985;103:1163-5.
- Yang CB, Freedman SF, Myers JS, Buckley EG, Herndon LW, Allingham RR. Use of latanoprost in the treatment of glaucoma associated with Sturge-Weber syndrome. Am J Ophthalmol 1998; 126:600-2.
- Vanlandingham BD, Brubaker RF. Combined effect of dorzolamide and latanoprost on the rate of aqueous humor flow. Am J Ophthalmol 1998;126:191-196.
- 64. Enyedi LB, Freedman SF. Safety and efficacy of brimonidine in children with glaucoma. J AAPOS 2001;5:281-4.
- Warwar RE, Bullock JD, Ballal D. Cystoid macular edema with anterior uveitis associated with latanoprost use. Experience and incidence in a retrospective review of 94 patients. Ophthalmology 1998;105:263-8.
- 66. Arcieri ES, Santana A, Rocha FN, Guapo GL, Costa VP. Bloodaqueous barrier changes after the use of prostaglandin analogues in patients with pseudophakia and aphakia. 6 month randomized trial. Arch Ophthalmol 2005;123:186-92.
- Fraunfelder FT, Meyer SM, Bagby GC, Dreis MW. Hematologic reactions to carbonic anhydrase inhibitors. Am J Ophthalmol 1985; 100:79-81.
- Fraunfelder FT, Bagby GC. Editorial. Monitoring patients taking oral carbonic anhydrase inhibitors. Am J Ophthalmol 2000;130: 221-3.
- Carins JE. Trabeculectomy: preliminary report of a new method. Am J Ophthalmol 1968;66:673-9.
- Cadera W, Pachtman MA, Cantor LB, Ellis FD, Helveston EM. Filtration surgery in childhood glaucoma. Ophthalmic Surg 1984; 15:319-22.
- Parc CE, Johnson DH, Oliver JE, Hattenhauer MG, Hodge DO. The long term outcome of glaucoma filtration surgery. Am J Ophthalmol 2001;132:27-35.
- Beauchamp GR, Parks MM. Filtering surgery in children: barriers to success. Trans Am Acad Ophthalmol Otolaryngol 1979;86:170-80.
- Adelman RA, Brauner SC, Afshari NA, Grosskreutz CL. Cataract formation after initial trabeculectomy in young patients. Ophthalmology 2003;110:625-9.
- Gressel MG, Heuer DK, Parrish RK. Trabeculectomy in young patients. Ophthalmology 1984;91:1242-6.
- Sturmer J, Broadway DC, Hitchings RA. Young patient trabeculectomy, assessment of risk factors for failure. Ophthalmology 1993; 100:928-39.
- Mandal AK, Naduvilath TJ, Jayagandan A. Surgical results of combined trabeculectomy-trabeculotomy for developmental glaucoma. Ophthalmology 1998;105:974-82.
- Zalish M, Leiba H, Oliver M. Subconjunctival injection of 5-Fluorouarcil following trabeculectomy for congenital glaucoma and infantile glaucoma. Ophthalmic Surg 1992;23:203-5.
- Whiteside-Michel J, Liebmann JM, Ritch R. Initial 5 fluorouracil trabeculectomy in young patients. Ophthalmology 1992;99:7-13.
- Chen CW. Enhanced intraocular pressure controlling effectiveness of trabeculectomy by local application of mitomycin C. Trans Asia Pacific Acad Ophthalmol 1983;9:172-7.
- Chen CW, Huang HT, Blair JS, Lee CC. Trabeculectomy with simultaneous topical application of mitomycin C in refractory glaucoma. J Ocular Pharmacol 1990;6:175-82.
- Palmer SS. Mitomycin as adjunct chemotherapy with trabeculectomy. Ophthalmology 1991;98:317-21.
- Bindlish R, Condon GP, Schlosser JD, D'Antonio J, Lauer KB, Lehrer R. Efficacy and safety of mitomycin C in primary trabeculectomy. Five year follow-up. Ophthalmology 2002;109:1336-42.

- Katz GJ, Higginbotham EJ, Lichter PR, Skuta GL, Musch DC, Bergstrom TJ, et al. Mitomycin C versus 5 fluorouracil in high risk glaucoma filtering surgery. Ophthalmology 1995;102:1263-9.
- Lama PJ, Fechtner RD. Antifibrotics and wound healing in glaucoma surgery. Surv Ophthalmol 2003;48:314-46.
- Argarwal HC, Sood NN, Sihota R, Sanga L, Honavar SG. Mitomycin C in congenital glaucoma. Ophthalmic Surg Lasers 1997;28: 979-85.
- Mandal AK, Walton DS, John T, Jayagandan A. Mitomycin Caugmented trabeculectomy in refractory glaucoma. Ophthalmology 1997;104:996-1003.
- Freedman SF, Mc Cormick K, Cox TA. Mitomycin C-augmented trabeculectomy with post op wound modulation in pediatric glaucoma. J AAPOS 1999;3:117-24.
- Beck AD, Wilson WR, Lynch MG, Lynn MJ, Noe R. Trabeculectomy with adjunctive mitomycin C in pediatric glaucoma. Am J Ophthalmol 1998;126:648-57.
- Sidoti PA, Belmonte SJ, Liebmann JM, Ritch R. Trabeculectomy with mitomycin C in the treatment of pediatric glaucoma. Ophthalmology 2000;107:422-9.
- Zacharia PT, Deppermann SR, Schuman JS. Ocular hypotony after trabeculectomy with mitomycin C. Am J Ophthalmol 1993;116: 214-326.
- Greenfield DS, Suner IJ, Miller MP, Dangas TA, Palmberg PF, Flynn HW. Endophthalmitis after filtering surgery with mitomycin. Arch Ophthalmol 1996;114:943-9.
- Waheed S, Ritterband DC, Greenfield DS, Liebmann JM, Sidoti PA, Ritch R. Bleb-related ocular infection in children after trabeculectomy with mitomycin C. Ophthalmology 1997;104:2117-20.
- Hu CY, Matsuo H, Tomita G, Suzuki Y, Araie M, Shirato S, et al. Clinical characteristics and leakage of functioning blebs after trabeculectomy with mitomycin C in primary glaucoma patients. Ophthalmology 2003;110:345-52.
- Wells AP, Corderio MF, Bunce C, Khaw PT. Cystic bleb formation and related complications in limbus—versus fornix based conjunctival flaps in pediatric and young adult trabeculectomy with mitomycin C. Ophthalmology 2003;110:2192-7.
- Hill RA, Heuer DK, Baerveldt G, Minckler DS, Martone JF. Molteno implantation for glaucoma in young patients. Ophthalmology 1991;98:1042-6.
- Netland PA, Walton DS. Glaucoma drainage implants in pediatric patients. Ophthalmic Surg 1994;24:723-9.
- Siegner SW, Netland PA, Urban RC, Williams AS, Richards DW, Latina MA, et al. Clinical experience with the Baerveldt glaucoma drainage implant. Ophthalmology 1995;102:1298-307.
- Perkins TW, Cardakli UF, Eisele JR, Kaufman PL, Heatly GA. Adjunctive mitomycin C in Moltino implant surgery. Ophthalmology 1995;102:91-7.
- Azuara Blanco A, Moster MR, Wilson RP, Schmidt CM. Simultaneous use of mitomycin C with Baerveldt implantation. Ophthalmic Surg Lasers 1997;28:992-7.
- Donahue SP, Keech, RV, Munden P, Scott WF. Baerveldt implant surgery in the treatment of advanced childhood glaucoma. J AAPOS 1997;1:41-5.
- Coleman AL, Smyth RJ, Wilson MR, Tam M. Initial clinical experience with the Ahmed glaucoma valve implant in pediatric patients. Arch Ophthalmol 1997;115:186-91.
- 102. Englert JA, Freedman SF, Cox TA. The Ahmed valve in refractory pediatric glaucoma Am J Ophthalmol 1999;127:34-42.
- 103. Wilson MR, Mendis U, Smith SD, Paliwal A. Ahmed glaucoma valve implant vs. trabeculectomy in the surgical treatment of glaucoma: a randomized clinical trial. Am J Ophthalmol 2000;130:267-73.
- 104. Djodeyre MR, Calvo JP, Gomez JA. Clinical evaluation and risk factors of time to failure of Ahmed glaucoma valve implant in pediatric patients. Ophthalmology 2001;108:614-20.

- Pereira ML, Araujo SV, Wilson RP, Azuara-Blanco A, Moster MR, Schmidt CM. Aqueous shunts for intractable glaucoma in infants. Ophthalmic Surg Lasers 2002;33:19-29.
- 106. Beck AD, Freedman S, Kammer J, Jin J. Aqueous shunt devices compared with trabeculectomy with mitomycin C for children in the first two years of life. Am J Ophthalmol 2003;136:994-1000.
- Budenz DL, Gedde SJ, Brandt JD, Kira D, Feuer W, Larson E. Baerveldt glaucoma implant in the management of refractory glaucomas. Ophthalmology 2004;111:2204-10.
- Hong CH, Arosemena A, Zurakowski D, Ayyala RS. Glaucoma drainage devices: a systematic literature review and current controversies. Surv Ophthalmol 2005;50:48-60.
- 109. Morad Y, Donaldson CE, Fracs F, Kim YM, Abdollel M, Levin AV. The Ahmed drainage implant in the treatment of pediatric glaucoma. Am J Ophthalmol 2003;135:821-9.
- Francis BA, DiLoreto DA, Chong LP, Rao N. Late-onset bacterial endophthalmitis following glaucoma drainage implantation. Ophthal Surg Lasers 2003;34:128-30.
- 111. Trigler L, Proia AD, Freedman SF. Fibrovascular ingrowth of the Ahmed glaucoma valve in children. Abstract AAPOS 2004. JAA-POS 2004;8:114.
- Chen TC, Walton DS. Goniosurgery for prevention of aniridic glaucoma. Arch Ophthalmol 1999;117:1144-8.
- Ho CL, Wong EY, Walton DS. Goniosurgery for glaucoma complicating chronic childhood uveitis. Arch Ophthalmol 2004;122: 838-44.
- 114. Al Faran MF, Tomey KF, AlMutlaq FA. Cyclocryotherapy in selected cases of congenital glaucoma. Ophthalmic Surg 1990;21: 794-0.
- Mastrobattista JM, Luntz M. Ciliary body ablation: where are we going and how did we get there? Surv Ophthalmol 1996;41:193-213.
- 116. Wagle NS, Freedman SF, Buckley EG, Davis JS, Biglan AW. Long-term outcome of cyclocryotherapy for refractory pediatric glaucoma. Ophthalmology 1998;105:1921-7.
- 117. Brancato R, Trabucchi G, Verdi M, Carassa RG, Gobbi PG. Diode and Nd:YAG laser contact transscleral cyclophotocoagulation in a human eye: a comparative histopathologic study of the lesions produced using a new fiber optic probe. Ophthalmic Surg 1994;25: 607-11.
- Izgi B, Demirci H, Demirci YK, Turker G. Diode laser cyclophotocoagulation in refractory glaucoma: comparison between pediatric and adult glaucoma. Ophthalmic Surg Lasers 2001;32:100-7.
- Dickens CJ, Nguyen N, Mora JS, Iwatch AG, Gaffney MM, Wong PC, et al. Long-term results of noncontact transscleral neodymium: YAG cyclophotocoagulation. Ophthalmology 1995;102:1777-81.
- Schuman JS, Bellows AR, Shingleton BJ, Latina MA, Allingham RR, Belcher CD, et al. Contact transscleral Nd:YAG laser cyclophotocoagulation. Ophthalmology 1992;99:1089-95.
- Neely DE, Plager DA. Endocyclophotocoagulation for management of difficult pediatric glaucomas. J AAPOS 2001;5:221-9.
- Culican SM, Kao J, Lueder GT, Tychsen L. Safety and efficacy of trans-scleral and endoscopic laser photocoagulation in the pediatric population. Abstract AAPOS 2004. JAAPOS 2004;8:79.
- Barkan O. Pathogenesis of congenital glaucoma. Am J Ophthalmol 1955;40:1-11.
- Shaffer RN. Pathogenesis of congenital glaucoma: gonioscopic and microscopic anatomy. Trans Am Acad Ophthalmol Otolaryngol 1955;59:297-308.
- Tawara A, Inomata H, Tsukamoto S. Ciliary body band width as an indicator of goniodysgenesis. Am J Opthalmol 1996;122:790-800.
- Maumenee AE. The pathogenesis of congenital glaucoma: a new theory. Trans Am Ophthalmol Soc 1958;56:507-69.
- 127. Worst JG. The cause and treatment of congenital glaucoma. Trans Am Acad Ophthalmol Otolaryngol 1964;68:766-88.
- 128. Kwitko ML. Congenital glaucoma. Can J Ophthalmol 1967;2:91-102.

- Anderson DR. The development of the trabecular meshwork and its abnormality in primary infantile glaucoma. Trans Am Ophthal Soc 1981;79:458-85.
- Tawara A, Inomata H. Developmental immaturity of the trabecular meshwork in juvenile glaucoma. Am J Ophthalmol 1984;98:82-97.
- 131. Wallace DK, Plager DA. Corneal diameter in childhood aphakic glaucoma. J Pediatr Ophthalmol Strabismus 1996;33:230-4.
- 132. Robin AL, Quigley HA, Pollack IP, Maumenee AE, Maumenee IH. An analysis of visual acuity, visual fields, and disk cupping in childhood glaucoma. Am J Ophthalmol 1979;88:847-58.
- Richardson KT, Ferguson WJ Jr, Shaffer RN. Long-term functional results in infantile glaucoma. Trans Am Acad Ophthalmol Otolaryngol 1967;71:833-6.
- Clothier CM, Rice NSC, Dobinson P, Wakefield E. Amblyopia in congenital glaucoma. Trans Opthalmol Soc UK 1979;99:427-31.
- Haas JS. End results of treatment in symposium: congenital glaucoma. Trans Am Acad Ophthalmol Otolaryngol 1954;59:333-41.
- 136. Barkan O. A new operation for chronic glaucoma. Restoration of physiological function by opening Schlemm's canal in direct magnified vision. Am J Ophthalmol 1936;19:951-66.
- 137. Barkan O. Operation for congenital glaucoma. Am J Ophthalmol 1942;25:552-67.
- 138. Barkan O. Goniotomy for congenital glaucoma. JAMA 1947;133: 526-33.
- Barkan O. Goniotomy for relief of congenital glaucoma. Br J Ophthalmol 1948;32:701-28.
- Barkan O. Surgery for congenital glaucoma. Am J Ophthalmol 1953;36:1523-33.
- Worst IG. Goniotomy. An improved method for chamber angle surgery in congenital glaucoma. Am J Ophthalmol 1964;57:185-200.
- Broughton WL, Parks MM. An analysis of treatment of congenital glaucoma by goniotomy. Am J Ophthalmol 1981;91:566-72.
- Shaffer RN. Prognosis of goniotomy in primary infantile glaucoma (trabeculodysgenesis). Trans Am Ophthalmol Soc 1982;80:321-5.
- Hoskins HD, Shaffer RN, Hetherington J. Goniotomy vs. trabeculotomy. J Pediatr Ophthalmol Strabismus 1984;21:153-8.
- 145. Catalano RA, King RA, Calhoun JH, Sargent RA. One versus two simultaneous goniotomies for the initial surgical procedure for primary infantile glaucoma. J Pediatr Ophthalmol Strabismus 1989; 26:9-13.
- 146. Allen L, Burian HM. Trabeculotomy ab externo. A new glaucoma operation: technique and results of experimental surgery. Am J Ophthalmol 1962;53:19-26.
- 147. Harms H, Dannheim R. Trabeculotomy, results and problems. Adv Ophthalmol 1970;22:121.
- Dannheim R. Trabeculotomy. Trans Am Acad Ophthalmol Otolaryngol 1972;76:375.
- McPherson SD. Results of external trabeculotomy. Am J Ophthalmol 1973;76:918-20.
- McPherson SD, Berry DP. Goniotomy vs. external trabeculotomy for developmental glaucoma. Am J Ophthalmol 1983;95:427-31.
- 151. Filous A, Brunova B. Results of the modified trabeculotomy in treatment of primary congenital glaucoma. J AAPOS 2002;6:182-6.
- 152. Anderson DA. Trabeculotomy compared to goniotomy for glaucoma in children. Ophthalmology 1983;90:805-6.
- 153. Mullaney PB, Selleck C, Al-Awad A, Al-Mesfer S, Zwan J Combined trabeculotomy and trabeculectomy as an initial procedure in uncomplicated congenital glaucoma. Arch Ophthalmol 1999;117: 457-60.
- 154. Luntz MH. The advantages of trabeculotomy over goniotomy. J Pediatr Ophthalmol Strabismus 1984;21:150-3.
- 155. Ikeda H, Ishigooka H, Muto T, Tanihara H, Nagata M. Long term outcome of trabeculotomy for the treatment of developmental glaucoma. Arch Ophthalmol 2004;122:1122-8.
- Beck AD, Lynch MG. 360 degree trabeculotomy for primary congenital glaucoma. Arch Ophthalmol 1995;113:1200-2.

- 157. Mendicino ME, Lynch MG, Drack A, Beck AD, Harbin T, Pollard Z, et al. Long-term surgical and visual outcomes in primary congenital glaucoma: 360 degree trabeculotomy versus goniotomy. J AAPOS 2000;4:205-10.
- Sneft SH, Tomey KF, Traverso CE. Neodymium–YAG laser goniotomy vs. surgical goniotomy. A preliminary study. Arch Ophthalmol 1989;107:1773-6.
- Melamed S, Latina MA, Epstein DL. Neodymium:YAG laser trabeculopuncture in juvenile open-angle glaucoma. Ophthalmology 1987;94:163-70.
- Haas J. Principles and problems of therapy in congenital glaucoma. Invest Ophthalmol 1968;7:140-6.
- Richardson KT, Ferguson WJ Jr, Shaffer RN. Long-term functional results in infantile glaucoma. Trans Am Acad Ophthalmol Otolaryngol 1967;71:833-6.
- Taylor RH, Ainsworth JR, Evans AR, Levin AV. The epidemiology of pediatric glaucoma: the Toronto experience. J AAPOS 1999;3: 308-15.
- Barsoum-Homsy M, Chevrette L. Incidence and prognosis of childhood glaucoma (a study of 63 cases). Ophthalmology 1986;93: 1323-7.
- Biglan AW, Hiles DA. The visual results following infantile glaucoma surgery. J Pediatr Ophthalmol Strabismus 1979;16:377-81.
- O'Reilly J, Lanigan B, O'Keeffe M. Long-term visual results following primary trabeculectomy for infantile glaucoma. Acta Ophthalmol Scand 2001;79:472-5.
- 166. Morgan KS, Black B, Ellis FD, Helveston EM. Treatment of congenital glaucoma. Am J Ophthalmol 1981;92:799-803.
- 167. Rice NS. Management of infantile glaucoma. Br J Ophthalmol 1972;56:294.
- Kushner BJ. Successful treatment of functional amblyopia associated with juvenile glaucoma. Graefe's Arch Clin Exp Ophthalmol 1988;226:150-3.
- Morin JD, Bryars JH. Causes of loss of vision in congenital glaucoma. Arch Ophthalmol 1980;98:1575-6.
- 170. Chandler PA. Surgery for congenital cataract. Am J Ophthalmol 1968;65:663-73.
- Phelps CD, Arafat NI. Open-angle glaucoma following surgery for congenital cataracts. Arch Ophthalmol 1977;95:1985-7.
- Pressman SH, Crouch ER. Pediatric aphakic glaucoma. Ann Ophthalmol 1983;15:568-73.
- Chrousos GA, Parks MM, O'Neill JF. Incidence of chronic glaucoma, retinal detachment and secondary surgery in pediatric aphakic patients. Ophthalmology 1984;91:1238-41.
- Keech RV, Tongue AC, Scott WE. Complications after surgery for congenital and infantile cataracts. Am J Ophthalmol 1989;108:136-41.
- Eustis SH, Walton RC, Ball SF. Pupillary block glaucoma following pediatric cataract extraction. Ophthalmic Surg 1990;21:413-5.
- 176. Vajpayee RB, Angra SK, Titiyal JS, Sharma YR, Chabbra VK. Pseudophakic pupillary-block glaucoma in children. Am J Ophthalmol 1991;111:715-8.
- 177. Simon JW, Mehta N, Simmons ST, Catalano RA, Lininger LL. Glaucoma after pediatric lensectomy/vitrectomy. Ophthalmology 1991;98(5):670-4.
- Parks MM, Johnson DA, Reed GW. Long-term visual results and complications in children with aphakia: a function of cataract type. Ophthalmology 1993;100(6):826-41.
- Mills MD, Robb RM. Glaucoma following childhood cataract surgery. J Pediatr Ophthalmol Strabismus 1994;31:355-60.
- Walton DS. Pediatric aphakic glaucoma: a study of 65 patients. Trans Am Ophthalmol Soc 1995;93:403-20.
- Asrani SG, Wilensky JT. Glaucoma after congenital cataract surgery. Ophthalmology 1995;102(4):863-7.
- Egbert JE, Wright MM, Dahlhauser KF, Keithahn MA, Letson RD, Summers GC. A prospective study of ocular hypertension and

glaucoma after pediatric cataract surgery. Ophthalmology 1995;102:1098-101.

- Johnson CP, Keech RV. Prevalence of glaucoma after surgery for PHPV and infantile cataracts. J Pediatr Ophthalmol Strabismus 1996;33:14.
- Russell-Eggitt I, Zamiri P. Review of aphakic glaucoma after surgery for congenital cataract. J Cataract Refract Surg 1997;23:664-8.
- Mori M, Keech RV, Scott WE. Glaucoma and ocular hypertension in pediatric patients with cataracts. J AAPOS 1997;1:98-101.
- Magnusson G, Abrahamsson M, Sjostrand J. Glaucoma following cataract surgery: an 18-year longitudinal follow-up. Acta Opthalmol Scand 2000;78:65-70.
- Chen TC, Walton DS, Bhatia LS. Aphakic glaucoma after congenital cataract surgery. Arch Ophthalmol 2004;122:1819-25.
- Simon JW. Discussion: glaucoma following childhood cataract surgery. J Pediatr Ophthalmol Strabismus 1994;31:361.
- Vishwanath M, Cheong-Leen R, Russell-Eggitt I, Rahi J. Is early surgery for congenital cataract a risk factor for glaucoma. Br J Ophthalmol 2004;88:905-10.
- 190. Rabiah P. Frequency and predictors of glaucoma after pediatric cataract surgery. Am J Ophthalmol 2004;137:30-7.
- 191. Hasselblad V, Buckley EG, Egbert J, Dahan E, Gimbel H, Johnson D, McClatchey S, Parks MM, Plager D, Maselli E. Does primary intraocular lens implantation prevent "aphakic" glaucoma in children? J AAPOS 2000;4(1):33-8.
- 192. Brady KM, Atkinson CS, Kilty LA, Hiles DA. Glaucoma after cataract extraction and posterior chamber lens implantation in children. J Cataract Refract Surg 1997;23(1):669-74.
- 193. Drews-Botsch C, Loupe D, Plager D, Medow N, Wilson E, Buckley E, Drack AV, Fawcett S. A comparison of grating visual acuity, strabismus, and reoperation outcomes among children with aphakia and pseudophakia after unilateral cataract surgery during the first six months of life. J AAPOS 2001;5:70-5.
- Allen L, Burian HM. The valve action of the trabecular meshwork. Am J Ophthalmol 1965;59:382.
- 195. Armaly MF. Studies on intraocular effects of the orbital parasympathetic pathway. I. Technique and effects on morphology. II. Effect on intraocular pressure. III. Effect on steady-state dynamics. Arch Ophthalmol 1959;61:14, 62:117, 62:817.
- Coleman DJ. Unified model for accommodative mechanism. Am J Ophthalmol 1970;69(6):1063-79.
- 197. Kaufman PL. Accommodation. In: Hart WM, editor. Adler's physiology of the eye; Clinical Application, 9th ed.St Louis (MO): CV Mosby; 1992. p. 391-411.
- Cheng KP, Hiles DA, Biglan AW, Pettapiece MC. Visual results after early surgical treatment of unilateral congenital cataracts. Ophthalmology 1991;98:903-10.
- 199. Hosal BM, Biglan AW, Elhan AH. High levels of binocular function are achievable after removal of monocular cataracts in children before 8 years of age. Ophthalmology 2000;107:1647-55.
- Brown SM, Archer S, Del Monte MA. Stereopsis and binocular vision after surgery for unilateral infantile cataract. J AAPOS 1999; 3:109-13.
- Schitabe H, Suda K, Mori Y, Dogru M, Nakamuta M, Sekiya Y, et al. Visual function following unilateral congenital cataract surgery. Am Orthopt J 1998;48:97-103.
- Birch EE, Stager D, Loeffler J, Weakley D. Early treatment of congenital unilateral cataract minimizes unequal competition. Invest Ophthalmol Vis Sci 1998;39:1560-6.
- Biglan AW, Simon J. The prevalence of blindness in Western Pennsylvania (1887-2000). Bull Allegheny County Med Soc 2004; 93:608-11.
- Rudanko S, Laatikainen L. Visual impairment in children born at full term from 1972 through 1989 in Finland. Ophthalmology 2004;111:2307-12.